## What is the best diagnosis?

- A. Neurotized nevus
- B. Neurofibroma
- C. Neurilemmoma
- D. Palisaded and encapsulated neuroma
- E. Fibrous papule

## **Neurotized Nevus**

## Pearls



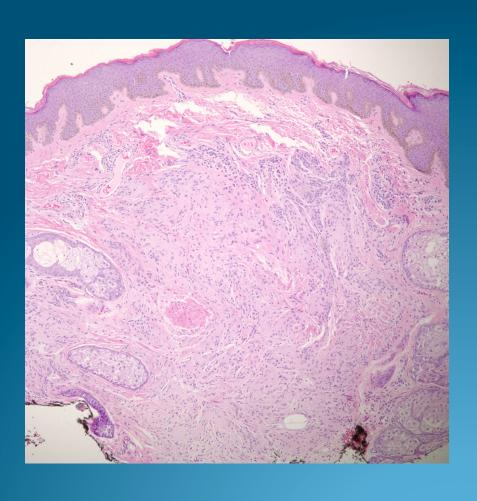

- May have conventional nests of melanocytic nevus with gradual transition to Type C or spindled nevus cells
- May be histologically indistinguishable from neurofibroma but will not have nerve roots.